

# Time-Dependent Test Characteristics of Head Computed Tomography in Patients Suspected of Nontraumatic Subarachnoid Hemorrhage

Daan Backes, MSc; Gabriel J.E. Rinkel, MD; Hans Kemperman, PhD;  
Francisca H.H. Linn, MD, PhD; Mervyn D.I. Vergouwen, MD, PhD

**Background and Purpose**—A recent study suggested that in patients with acute headache suspicious of nontraumatic subarachnoid hemorrhage (SAH), cerebrospinal fluid (CSF) analysis is not needed to rule out SAH if head CT performed  $\leq 6$  hours after ictus is negative. Before implementation in daily practice, these results need replication. Therefore, we investigated test characteristics of head CT in patients with a clinical suspicion of SAH.

**Methods**—Patients suspicious of SAH and a normal level of consciousness presenting to our tertiary care hospital between 2005 and 2012 were included. All patients had a head CT interpreted by experienced neuroradiologists and CSF spectrophotometry if head CT was negative or inconclusive. We determined test characteristics with 95% confidence intervals (CI) for nontraumatic SAH of head CT performed  $\leq 6$  or  $> 6$  hours after onset of headache.

**Results**—Sensitivity of head CT  $\leq 6$  hours after ictus ( $n=137$ ) was 98.5% (95% CI, 92.1%–100%), diagnosing all patients with aneurysmal and perimesencephalic SAH, but not with a cervical arteriovenous malformation. Sensitivity of head CT performed  $> 6$  hours after ictus ( $n=113$ ) was 90.0% (95% CI, 76.3–97.2). After exclusion of patients with an atypical presentation without headache, sensitivity, specificity, negative predictive value, and positive predictive value of head CT  $\leq 6$  hours were all 100%.

**Conclusions**—In patients presenting with acute headache and a normal head CT  $\leq 6$  hours after ictus, as interpreted by experienced neuroradiologists, there is no added value of CSF analysis. In patients with an atypical presentation without headache and in patients presenting  $> 6$  hours after ictus, CSF analysis is still indicated. (*Stroke*. 2012;43:2115-2119.)

**Key Words:** cerebrospinal fluid ■ computed tomography ■ headache ■ lumbar puncture ■ neck pain  
■ spectrophotometry ■ subarachnoid hemorrhage

See related article, p 2031.

The diagnosis of nontraumatic subarachnoid hemorrhage (SAH) can be challenging. One-third of patients with SAH present with headache as the only symptom.<sup>1</sup> Conversely, in patients presenting to general practice, sudden headache is caused by SAH in only 12% of patients.<sup>2</sup> Nevertheless, a diagnosis of aneurysmal SAH should never be missed, because early diagnosis and treatment of aneurysmal SAH are associated with better functional outcomes.<sup>3</sup>

Common practice for diagnostic evaluation of patients suspected of having SAH is a head CT and a subsequent lumbar puncture for cerebrospinal fluid (CSF) analysis if head CT is negative or inconclusive.<sup>4,5</sup> A recent study suggested that a lumbar puncture is not needed if a third-generation head CT scan performed within 6 hours after headache onset and interpreted by a qualified radiologist excludes the presence of blood in the subarachnoid space.<sup>6</sup>

Criticisms of that study are that not all patients received lumbar puncture after a negative head CT scan and data were not replicated in a separate data set.

The purpose of the present study was to determine the test characteristics of head CT scan performed  $\leq 6$  hours after ictus in a cohort of patients with a clinical suspicion of SAH. All patients with negative or inconclusive CT scan underwent a lumbar puncture.

## Materials and Methods

This study was conducted at the University Medical Center Utrecht, the Netherlands, which is a tertiary referral center for patients with SAH. Approval was obtained from the Institutional Research Ethics Board. We included all patients presenting to our emergency department between January 1, 2005, and January 1, 2012, with a clinical suspicion of nontraumatic SAH and a normal level of consciousness (defined as Glasgow Coma scale score of 15).<sup>7</sup> Patients were retrieved from 2 prospective databases. The first

Received March 27, 2012; accepted April 27, 2012.

From the Department of Neurology and Neurosurgery (D.B., G.J.E.R., F.H.H.L., M.D.I.V.), UMC Utrecht Stroke Center, Utrecht, the Netherlands; Department of Clinical Chemistry and Haematology (H.K.), Rudolf Magnus Institute of Neuroscience, University Medical Center Utrecht, Utrecht, the Netherlands; Central Military Hospital (F.H.H.L.), Utrecht, the Netherlands.

Correspondence to Mervyn D.I. Vergouwen, MD, PhD, UMC Utrecht Stroke Center, Department of Neurology and Neurosurgery, Room G03-228, Rudolf Magnus Institute of Neuroscience, University Medical Center Utrecht, Heidelberglaan 100, 3584 CX Utrecht, the Netherlands. E-mail M.D.I.Vergouwen@umcutrecht.nl

© 2012 American Heart Association, Inc.

*Stroke* is available at <http://stroke.ahajournals.org>

DOI: 10.1161/STROKEAHA.112.658880



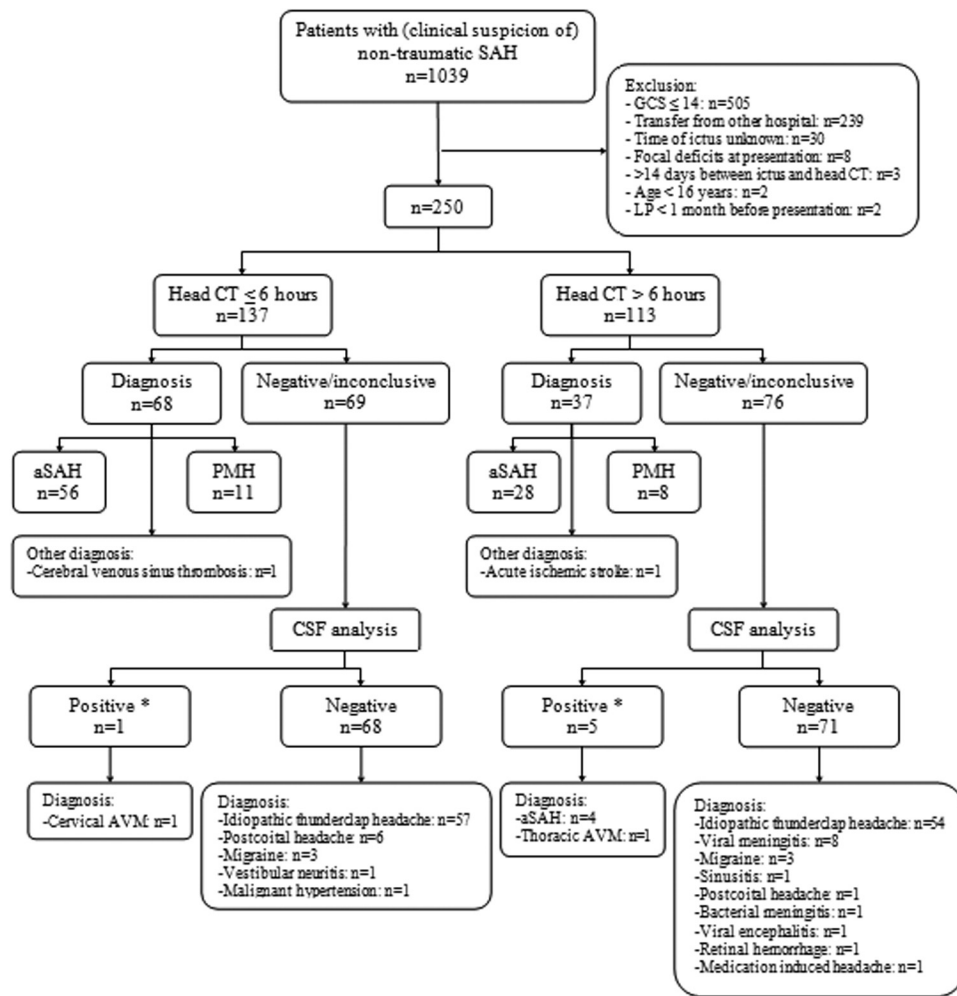

**Figure 1.** Flow chart. SAH indicates (aneurysmal) subarachnoid hemorrhage; GCS, Glasgow Coma Scale; CT, computed tomography; LP, lumbar puncture; PMH, perimesencephalic hemorrhage; CSF, cerebrospinal fluid; AVM, arteriovenous malformation. \*Positive result was based on absorption spectrophotometry with a cut off value >0.05 at 458 nm for bilirubin.

database included consecutive patients with confirmed SAH and the second included all patients receiving lumbar puncture with CSF spectrophotometry. Exclusion criteria were: (1) Glasgow Coma scale score ≤14; (2) referral from another hospital with a confirmed diagnosis of SAH; (3) unknown time of ictus; (4) focal deficits at presentation; (5) >14 days between ictus and diagnostic work-up; (6) age younger than 16 years; and (7) lumbar puncture in the month before presentation.

According to our institutional protocol, all patients with a clinical suspicion of SAH undergo a plain head CT scan as part of their diagnostic work-up. If the CT scan does not reveal a diagnosis, then a lumbar puncture is performed for CSF analysis at least 12 hours after ictus. Our institutional protocol did not change during the study period. All patients were scanned with a modern 16 to 256 slices per rotation multidetector row third-generation scanner with a slice thickness of 5 mm. All scans were interpreted by experienced neuroradiologists. The CSF was protected from (day)light in aluminum foil and centrifuged at 1500 rotations per minute during 10 minutes. The supernatant was stored at 4°C until analysis. The CSF was analyzed using visual inspection and absorption spectrophotometry for the presence of bilirubin. Spectrophotometry was performed with a Beckman DU 650 spectrophotometer (Beckman Coulter). The diagnosis of SAH was made if plain head CT scan showed blood in the subarachnoid space or if CSF spectrophotometry was positive for bilirubin, which was defined as an absorption level >0.05 at wavelength 458 nm. Data regarding time of ictus and time of head CT were extracted from electronic patient files.

We calculated sensitivity, specificity, positive likelihood ratio, negative likelihood ratio, positive predictive value, and negative

predictive value of head CT scans for nontraumatic SAH with 95% confidence intervals. Test characteristics of head CT were determined in all patients and in subgroups of patients with head CT ≤6 hours and >6 hours after ictus.

**Table 1. Baseline Characteristics**

Characteristics	All Patients, N=250	Head CT ≤6 Hours After Ictus, N=137	Head CT >6 Hours After Ictus, N=113
Median age, y (range)	48 (17–88)	47 (18–83)	49 (17–88)
Women (%)	167 (66.8)	91 (66.4)	76 (67.3)
Median VAS (range), n=147	10 (4–10)	10 (5–10)	9 (4–10)
Symptoms at ictus (%)			
Headache	247 (98.8)	135 (98.5)	112 (99.1)
Vomiting	119 (47.6)	71 (51.8)	48 (42.5)
Neck pain	99 (39.6)	59 (43.1)	40 (35.4)
Worst headache of life	113 (45.2)	66 (48.2)	47 (41.6)
Transient loss of consciousness	39 (15.6)	24 (17.5)	15 (13.3)
Neck stiffness at presentation	72 (28.8)	40 (29.2)	32 (28.3)

CT indicates computed tomography; VAS, visual analogue scale.



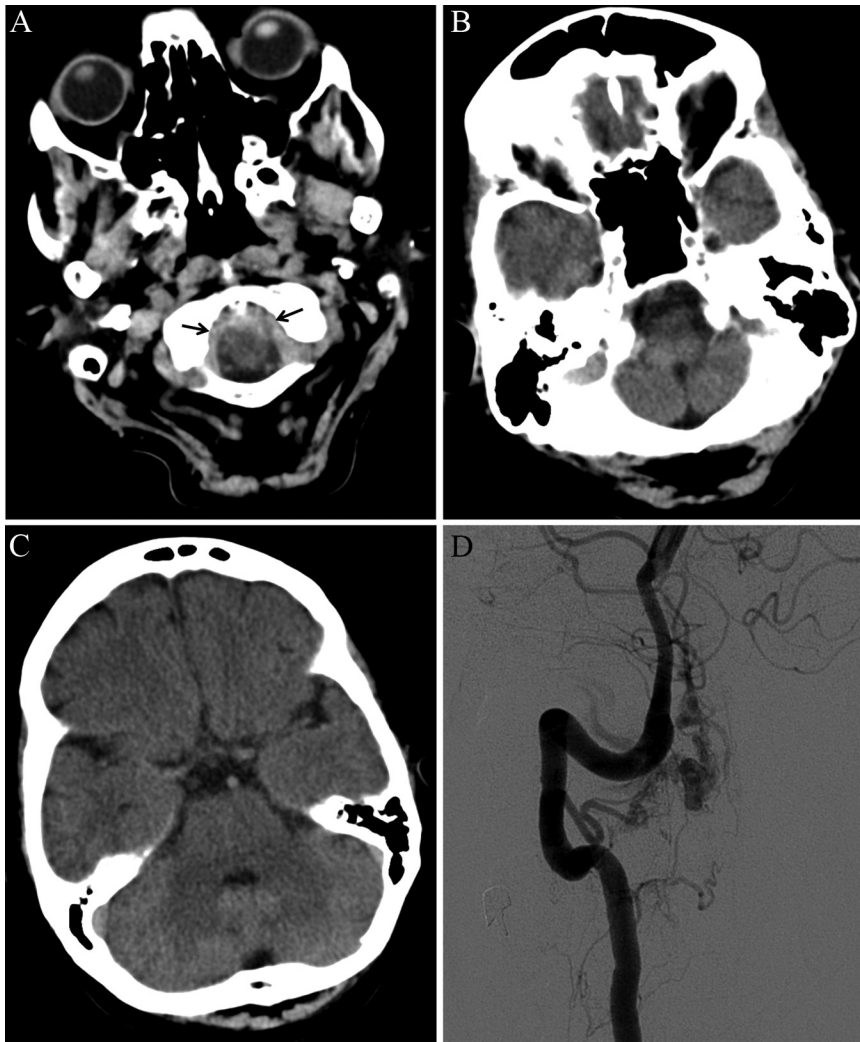

**Figure 2.** Head computed tomography (CT) and conventional angiography of patient with cervical arteriovenous malformation. Imaging results in a patient who presented with acute neck pain, nausea, and neck stiffness. Head CT (panels A–C) showed hyperdensity at the level of the foramen magnum (arrows), but was determined inconclusive. Conventional angiogram (panel D) showed the presence of a cervical arteriovenous malformation.

## Results

During the study period, 1039 patients presented to our hospital with a clinical suspicion or diagnosis of SAH. A total of 789 patients were excluded, mainly because of a Glasgow Coma scale score of  $\leq 14$  on admission or initial presentation to another hospital, leaving 250 patients for further analysis (Figure 1). Baseline characteristics of included patients are shown in Table 1.

A head CT scan was performed within 6 hours after symptom onset in 137 patients (54.8%), which revealed a diagnosis in 68 patients (Figure 1). In the 69 patients with negative or inconclusive CT results, a lumbar puncture was performed that was positive for bilirubin in 1 patient. This

patient presented with acute neck pain, nausea, and neck stiffness, but no headache, had an inconclusive CT scan, and finally had bleeding from a cervical arteriovenous malformation diagnosed. Head CT and digital subtraction angiography of this patient are shown in Figure 2.

A head CT scan was performed  $>6$  hours after ictus in 113 patients (45.2%), which revealed a diagnosis in 37 patients (Figure 1). In the 76 patients with a negative or inconclusive head CT, lumbar punctures were performed that were positive for bilirubin in 5 patients (aneurysmal SAH,  $n=4$ ; thoracic arteriovenous malformation,  $n=1$ ). The patients with aneurysmal SAH and negative or inconclusive head CT were scanned between 27 hours and 10 days after ictus.

**Table 2. Test Characteristics of Head Computed Tomography in Patients Presenting With a Clinical Suspicion of Subarachnoid Hemorrhage Stratified by Timing of Scan**

Time From Onset of Symptoms to Head CT	N of Patients	% Sensitivity (95% CI)	% Specificity (95% CI)	Likelihood Ratio (95% CI)		% Predictive Value (95% CI)	
				Positive	Negative	Positive	Negative
All patients	250	95.4 (89.5–98.5)	100 (97.4–100)	Infinity	0.05 (0.02–0.11)	100 (96.5–100)	96.6 (92.2–98.9)
$\leq 6$ hr	137	98.5 (92.1–100)	100 (94.8–100)	Infinity	0.02 (0.00–0.10)	100 (94.6–100)	98.6 (92.3–100)
$>6$ hr	113	90.0 (76.3–97.2)	100 (95.1–100)	Infinity	0.10 (0.04–0.25)	100 (90.3–100)	94.8 (87.2–98.6)

CI indicates confidence interval; CT, computed tomography.

**Table 3. Test Characteristics of Head Computed Tomography in Patients Presenting With a Clinical Suspicion of Subarachnoid Hemorrhage and Acute Headache Stratified by Timing of Scan**

Time From Onset of Symptoms to Head CT	N of Patients	% Sensitivity (95% CI)	% Specificity (95% CI)	Likelihood Ratio (95% CI)		% Predictive Value (95% CI)	
				Positive	Negative	Positive	Negative
All patients	247	97.2 (91.9–99.4)	100 (97.4–100)	Infinity	0.03 (0.01–0.09)	100 (96.5–100)	97.9 (94.0–99.6)
≤6 hours	135	100 (94.6–100)	100 (94.8–100)	Infinity	0.00 (0.00–0.04)	100 (94.6–100)	100 (94.8–100)
>6 hours	112	92.3 (79.1–98.4)	100 (95.1–100)	Infinity	0.08 (0.03–0.23)	100 (90.3–100)	96.1 (88.9–99.2)

CI indicates confidence interval; CT, computed tomography.

The sensitivity of head CT for the entire study population was 95.4% (95% CI, 89.5–98.5; Table 2). In patients who underwent head CT within 6 hours after symptom onset, sensitivity was 98.5% (95% CI, 92.1–100). In patients scanned >6 hours after ictus, sensitivity was 90.0% (95% CI, 76.3–97.2; Table 2). The sensitivity, specificity, positive predictive value, and negative predictive value of head CT performed within 6 hours after ictus were all 100% when only patients with acute headache were analyzed (Table 3).

### Discussion

Head CT is a very sensitive diagnostic test in patients with a clinical suspicion of nontraumatic SAH and a normal level of consciousness on admission. In patients who had CT imaging within 6 hours after onset of acute headache, a negative CT ruled out SAH. However, CT within 6 hours after symptom onset failed 1 patient with only neck pain who had an inconclusive CT; finally, bleeding from a cervical arteriovenous malformation was diagnosed.

Previous studies on test characteristics of head CT for SAH found sensitivities ranging between 90% and 100%.<sup>4,8–12</sup> The discrepancy of most studies with our findings can be explained by longer cut-off points for time delay between onset of headache and imaging ranging from 12 to 24 hours after ictus, the use of first- or second-generation CT scanners, and the use of tests other than absorption spectrophotometry as a gold standard. The majority of these studies only calculated sensitivity but not specificity, negative predictive value, or positive predictive value, because only patients with a final diagnosis of SAH were included.<sup>8–10,12</sup> Only 1 previous study investigated test characteristics of head CT scan for the diagnosis of SAH with 6 hours as a cut-off point, and the results of that study are in line with those of our study.<sup>6</sup> However, there are a few differences between the previous study and our study. The diagnosis of SAH can be difficult because not all patients with SAH present with acute headache; however, they may present with atypical features such as isolated neck pain, back pain, chest pain, or an acutely confused state.<sup>13–18</sup> Therefore, we included all patients who had a diagnostic work-up for a clinical suspicion of SAH, including those with a less obvious clinical presentation without headache. Also, in our study all patients with a negative CT underwent lumbar puncture, which is, in our view, a better gold standard than the absence of rebleeding during follow-up, which was previously used in a substantial proportion of patients to rule out in retrospect the diagnosis of SAH.<sup>6</sup> The incidence of SAH was much higher in our study compared with the previous study.<sup>6</sup> This difference most

likely results from a lower threshold in the previous study to give patients presenting with headache a diagnostic work-up of SAH. It is unlikely that the difference in the incidence of SAH influenced test characteristics.

Our results imply that in patients with a clinical suspicion of SAH presenting with acute headache and a negative head CT within 6 hours after ictus, there is no longer a need to perform a lumbar puncture for CSF analysis. However, in patients with an atypical presentation without headache and a negative or inconclusive head CT within 6 hours after ictus, a lumbar puncture is still needed because it may reveal the presence of bilirubin secondary to a hemorrhage from a spinal arteriovenous malformation.<sup>16</sup>

The strength of our study is that all included patients with a normal head CT had a lumbar puncture for CSF analysis including absorption spectrophotometry. It is unlikely that we missed any patients with SAH because this method has 100% sensitivity for the diagnosis of SAH when it is performed between 12 hours and 2 weeks after ictus.<sup>19</sup> A limitation of our study might be the retrospective design. We were unable to retrieve the time of symptom onset in 30 patients, which might have resulted in selection bias. However, we know from daily practice that some patients simply do not remember the exact time of onset. Finally, our results cannot be extrapolated to low-volume centers with radiologists who are less experienced to diagnose SAH on head CT scans. Our study was conducted in a high-volume tertiary care hospital and head CT scans were interpreted by qualified neuroradiologists who routinely interpret head CT images.

### Conclusions

In conclusion, we showed that in patients with acute headache and a normal level of consciousness, third-generation head CT performed within 6 hours after symptom onset is a perfect tool to diagnose SAH. There is no added value of CSF analysis for absorption spectrophotometry in this group of patients. However, a lumbar puncture for CSF analysis is still necessary to rule out SAH in a subgroup of patients presenting within 6 hours after ictus with an atypical presentation without sudden headache, and in all patients presenting >6 hours after symptom onset if head CT is negative or inconclusive. We emphasize that our results only can be extrapolated to high-volume tertiary care centers where head CT scans are interpreted by experienced neuroradiologists.

### Disclosures

None.

## References

1. Ferro JM, Lopes J, Melo TP. Investigation into the causes of delayed diagnosis of subarachnoid hemorrhage. *Cerebrovasc Dis.* 1991;1:160–164.
2. Linn FH, Wijdicks EF, van der Graaf Y, Weerdesteyn-van Vliet FA, Bartelds AI, van Gijn J. Prospective study of sentinel headache in aneurysmal subarachnoid haemorrhage. *Lancet.* 1994;344:590–593.
3. Phillips TJ, Dowling RJ, Yan B, Laidlaw JD, Mitchell PJ. Does treatment of ruptured intracranial aneurysms within 24 hours improve clinical outcome? *Stroke.* 2011;42:1936–1945.
4. van der Wee N, Rinkel GJ, Hasan D, van Gijn J. Detection of subarachnoid haemorrhage on early CT: is lumbar puncture still needed after a negative scan? *J Neurol Neurosurg Psychiatry.* 1995;58:357–359.
5. Bø SH, Davidsen EM, Gulbrandsen P, Dietrichs E. Acute headache: a prospective diagnostic work-up of patients admitted to a general hospital. *Eur J Neurol.* 2008;15:1293–1299.
6. Perry JJ, Stiell IG, Sivilotti ML, Bullard MJ, Édmond M, Symington C, et al. Sensitivity of computed tomography performed within six hours of onset of headache for diagnosis of subarachnoid hemorrhage: prospective cohort study. *BMJ.* 2011;343:d4277.
7. Teasdale G, Jennett B. Assessment of coma and impaired consciousness. A practical scale. *Lancet.* 1974;2:81–84.
8. Sames TA, Storow AB, Finkelstein JA, Magoon MR. Sensitivity of new-generation computed tomography in subarachnoid hemorrhage. *Acad Emerg Med.* 1996;3:16–20.
9. Sidman R, Connolly E, Lemke T. Subarachnoid hemorrhage diagnosis: lumbar puncture is still needed when computed tomography scan is normal. *Acad Emerg Med.* 1996;3:827–831.
10. Lourenco AP, Mayo-Smith WW, Tubbs RJ, Sidman R. Does 16-detector computed tomography improve detection of non-traumatic subarachnoid hemorrhage in the Emergency Department? *J Emerg Med.* 2009;36:171–175.
11. Boesiger BM, Shiber JR. Subarachnoid hemorrhage diagnosis by computed tomography and lumbar puncture: are fifth generation CT scanners better at identifying subarachnoid hemorrhage? *J Emerg Med.* 2005;29:23–27.
12. Byyny RL, Mower WR, Shum N, Gabayan GZ, Fang S, Baraff LJ. Sensitivity of noncontrast cranial computed tomography for the emergency department diagnosis of subarachnoid hemorrhage. *Ann Emerg Med.* 2008;51:697–703.
13. Barton CW. Subarachnoid hemorrhage presenting as acute chest pain: a variant of le coup de poignard. *Ann Emerg Med.* 1988;17:977–978.
14. Schattner A. Pain in the neck. *Lancet.* 1996;348:411–412.
15. Adams HP Jr, Jergenson DD, Kassell NF, Sahs AL. Pitfalls in the recognition of subarachnoid hemorrhage. *JAMA.* 1980;244:794–796.
16. Ahmed J, Blakeley C, Sakar R, Aktar K, Hashemi K. Acute neck pain, an atypical presentation of subarachnoid hemorrhage. *Emerg Med J.* 2007;24:e23.
17. Reijneveld JC, Wermer M, Boonman Z, van Gijn J, Rinkel GJ. Acute confusional state as presenting feature in aneurysmal subarachnoid hemorrhage: frequency and characteristics. *J Neurol.* 2000;247:112–116.
18. Adams HP Jr, Kassell NF, Boarini DJ, Kongable G. The clinical spectrum of aneurysmal subarachnoid hemorrhage. *J Stroke Cerebrovasc Dis.* 1991;1:3–8.
19. Vermeulen M, Hasan D, Blijenberg BG, Hijdra A, van Gijn J. Xanthochromia after subarachnoid haemorrhage needs no revisitation. *J Neurol Neurosurg Psychiatry.* 1989;52:826–828.

**Time-Dependent Test Characteristics of Head Computed Tomography in Patients Suspected of Nontraumatic Subarachnoid Hemorrhage**  
Daan Backes, Gabriel J.E. Rinkel, Hans Kemperman, Francisca H.H. Linn and Mervyn D.I. Vergouwen

*Stroke*. 2012;43:2115-2119; originally published online July 19, 2012;

doi: 10.1161/STROKEAHA.112.658880

*Stroke* is published by the American Heart Association, 7272 Greenville Avenue, Dallas, TX 75231

Copyright © 2012 American Heart Association, Inc. All rights reserved.

Print ISSN: 0039-2499. Online ISSN: 1524-4628

The online version of this article, along with updated information and services, is located on the World Wide Web at:

<http://stroke.ahajournals.org/content/43/8/2115>

**Permissions:** Requests for permissions to reproduce figures, tables, or portions of articles originally published in *Stroke* can be obtained via RightsLink, a service of the Copyright Clearance Center, not the Editorial Office. Once the online version of the published article for which permission is being requested is located, click Request Permissions in the middle column of the Web page under Services. Further information about this process is available in the [Permissions and Rights Question and Answer](#) document.

**Reprints:** Information about reprints can be found online at:  
<http://www.lww.com/reprints>

**Subscriptions:** Information about subscribing to *Stroke* is online at:  
<http://stroke.ahajournals.org/subscriptions/>